

# MULTIPLE METASTATIC GIANT CELL CARCINOMA EX PLEOMORPHIC ADENOMA LEADING TO RESPIRATORY FAILURE IN THE HEAD AND NECK REGION

BAŞ VE BOYUN BÖLGESİNDE ÇOKLU METASTAZ YAPMIŞ Başvuru: 04.05.2016 SOLUNUM SIKINTISINA YOL AÇAN DEV KARSİNOMA EX Kabul: 26.07.2016 PLEOMORFİK ADENOM Yayın: 26.07.2016

Baş Boyun Cerrahisi

Fahrettin Yılmaz<sup>1</sup>, Gökhan Altın<sup>1</sup>, Ahmet Mahmut Tekin<sup>1</sup>, İlknur Türkmen<sup>1</sup>, Aslı Çakır<sup>1</sup>

<sup>1</sup> İstanbul Medipol Üniversite Hastanesi

### Özet

### Karsinoma ex pleomorfik adenom primer veya rekürren pleomorfik adenomun karsinomatöz transformasyonu olan nadir bir tümördür. Bu tümörlerin en yaygın klinik prezentasyonu parotis bezinde sert kitle olmasıdır. Bizim olgumuz boyunda kitle ve solunum sıkıntısı ile başvuran 75 yaşındaki erkek hastaydı. Hastanın 20 yıllık bir hikayesi bulunmaktaydı. Klinik muayenede sol parotisten kaynaklanan boynunun sol tarafında 2. bölgeyi de tamamen doldurmuş sert, fikse, çok sayıda lobüllü olan kitle mevcuttu. Fasyal sinir fonksiyonları salimdi. Ayrıca frontal bölgede, skalp altında, sol kulak aurikulasında ve sol sternokleidomastoid kas yüzeyelinde sert, mobil kitleleri mevcuttu. Orofarenks muayenesinde kitle etkisiyle sol tonsil loju uvulayı da iterek orta hattı belirgin bir şekilde geçmişti. Boyun MR'ında solda kafa tabanında, parotit alanı dolduran, süperiorda rosenmüller fossa seviyesinde, rossen müller fossayı soldan daraltan, orta hatta doğru uzanım gösteren, orofarenks düzeyinde hava lümenini belirgin derecede oblitere eden, mastikatör alan, parafarengeal alanı kaplayan parotis lojunda cilt-cilt altına doğruda uzanan, kaudalde hyoid kemik seviyesine kadar uzanan, ölçülebilen boyutu 9x10 cm boyutlarında T1 hafif hiperintens T2 hiperintens, lobüle konturlu, kontrast tutan solid kitle izlenmekteydi. Hastaya cerrahi olarak total parotidektomi ve sol boyun diseksiyonu uygulandı. Ayrıca baştaki ve boyundaki diğer kitleler de eksize edildi. Parotisteki kitle karsinoma ex pleomorfik adenom, baş ve boyun bölgesindeki çıkarılan diğer kitlelerin patolojik tanıları ise karsinoma ex pleomorfik adenom metastazı olarak rapor edildi. Lokal olarak agresif seyreden bu tümörlerin solunum sıkıntısna yol açacak şekilde boyutunun büyük olması, baş ve boyun bölgesinde yüzeyel olarak cildin hemen altında multiple metastazlara yol açması çok nadir olarak görülmektedir.

### **Abstract**

Carcinoma ex pleomorphic adenoma is a rare tumor that results from the carcinomatous transformation of a primer or recurrent pleomorphic adenoma. A 75-year-old male patient presented with a solid mass in his neck and respiratory failure. The patient had a 20-year history of this disease. A clinical examination revealed a solid and fixed mass with a number of lobules that fully pervaded the 2nd region on the left side of the neck, arising from the left parotid. Facial nerve functions were good. Furthermore, solid and mobile masses were identified in the frontal region, below the scalp, in the auricle of the left ear and the in left superficial layer of the sternocleidomastoid muscle. An oropharynx examination revealed that the left tonsil region had passed to the midline of the neck, pushing the uvula under the effect of the mass. In an MRI of the neck, the image involved the masticatory and parapharyngeal area that filled in the left parotid on the skull base, narrowed the Rosenmuller fossa on the left superior and obliterated significantly the air lumen on the oropharynx level. The mass extended to the hyoid bone in the caudal and to the bottom of skinto-skin in parotid region. The measurable size of the mass was 9 x 10 cm. The patient underwent a total parotidectomy and a left neck dissection in surgery. and in addition, other masses in the neck and the head were excised.

Anahtar kelimeler: Dev karsinoma ex pleomorfik Keywords: Giant carsinoma ex pleomorhpic adenom,

Göztepe Mah. Metin sok. No:4 34214 Bagcılar /İstanbuıl drtekinahmet@gmail.com

Sorumlu Yazar: Ahmet Mahmut Tekin, İstanbul Medipol Üniversite Hastanesi

Entcase 2016;3:234

Sayfa 1/8



adenom, Solunum sıkıntısı Multiple metastaz

Respiraory failured Multiple metastatic

#### Introduction

Salivary gland neoplasms constitute 3–4 percent of all head and neck tumors, affecting around 2.5-3/100,000 people each year [1]. Pleomorphic adenomas are the most commonly found tumors among salivary gland tumors, with 90 percent located in the parotid with a superficial lobe origin, and 10 percent with a deep lobe origin [2]. After surgical treatment, pleomorphic adenomas may reoccur between 1–46 years later. The malignant transformation of such tumors is a rare condition, occurring in only 3–4 percent of cases. The malign type, known as carcinoma ex pleomorphic adenoma is frequently observed in long-term or recurrent cases [3]. Less than 2 percent of pleomorphic adenoma cases may be histologically presented with a benign but clinically and highly malignant table [4], and in these cases, bone, liver, lung and regional lymphatic metastases have also been reported, as well as the local aggressive progress [5]. In our case, the carcinoma ex pleomorphic adenoma had existed for a long time and had grown to a very large size, leading to ocal metastasis in head and neck region, and is presented and discussed in this paper with reference to previous literature.

### **Case Report**

A 75-year-old male patient was admitted with a hard mass in the neck, and suffering from respiratory failure. The patient had a 20-year history of this disease. A clinical examination revealed a solid fixed mass with a number of lobules that fully pervaded the 2<sup>nd</sup> region on the left side of the neck, arising from the left parotid. Facial nerve function was good. Furthermore, solid and mobile masses were identified in the left superficial layer of the sternocleidomastoid muscle and the auricle of left ear under the scalp in the frontal region. During an oropharynx examination it was observed that the left tonsil region had passed to the midline of the neck, pushing the uvula under the effect of the mass. In an MRI of the neck, the image involved the masticatory and parapharyngeal area that filled in the left parotid on the skull base, narrowed the Rosenmuller fossa on the left superior and obliterated significantly the air lumen on the oropharynx level. The mass extended to the hyoid bone in the caudal and to the bottom of skin-to-skin in parotid region. The measurable size of the mass was 9 x 10 cm. In the MRI the T1 was mildly hyperintense and T2 was a hyperintense lobule-contoured contrast-enhancingsolid mass (Figure 1a,1b,1c,2,3).

Entcase 2016;3:234 Sayfa 2/8

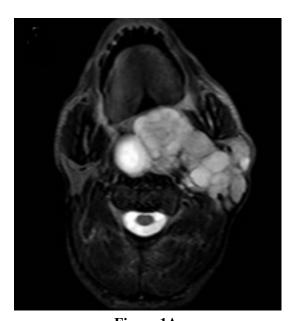

**Figure 1A**Mass axial MR image in sections

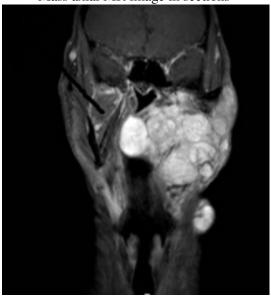

Figure 1B
Mass coronal MR image in sections

Entcase 2016;3:234 Sayfa 3/8

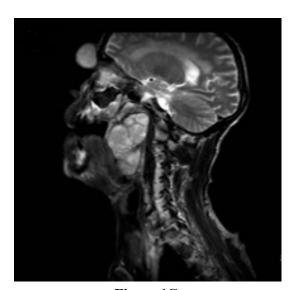

**Figure 1C**Mass sagittal MR image in sections.

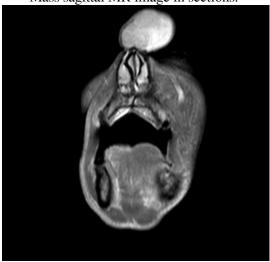

Figure 2
MR imaging appearance of the mass in the frontal region

Entcase 2016;3:234 Sayfa 4/8

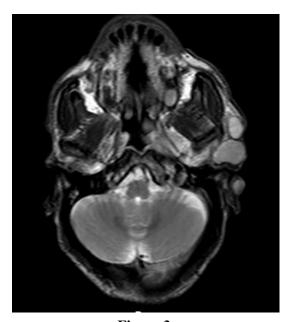

Figure 3
Parotid induced lesions and MR appearance of the mass under the skin in the left auricle.

The patient underwent a total parotidectomy and a left neck dissection, during which other masses in the neck and the head were excised (Figure 4).

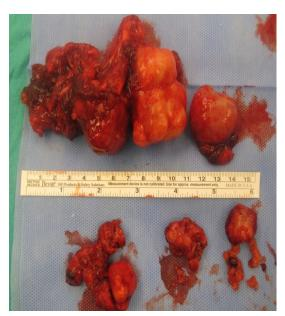

Figure 4
Surgically removed specimen

A heterogeneous off-white tumoral lesion containing necrotic areas, with a large diameter of 6 and 4.2 cm, having shiny appearance, lobule-contoured with bleeding on section faces was observed in a macroscopic examination of the material. In a microscopic examination, a tumoral lesion was found infiltrating the skin with an infiltrative and expansile growth pattern, but containing no necrosis or perineural invasion. The tumor included a pleomorphic adenoma in the chondromyxoid stroma and an intertwined adenoid cystic carcinomas that had invaded in large areas extensively, ductal adenocarcinoma, adenocarcinoma and malignant component with NOS pattern. These findings suggest that the mass in the parotid gland was a carcinoma ex pleomorphic adenoma, while the pathological diagnoses of the masses extracted from the head and neck region pointed to carcinoma ex pleomorphic adenoma metastasis(Figure 5a,5b,5c).

Entcase 2016;3:234 Sayfa 5/8

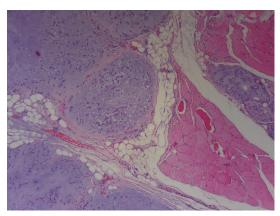

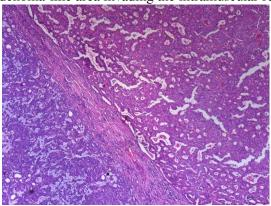

Figure 5B

Two different carcinoma areas (right side: carcinoma showing ductal differentiation; left side: like adenoid cystic carcinoma) (HEx40)

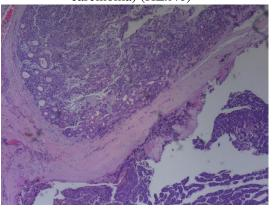

**Figure 5**C Adenocarcinoma NOS-like domain (HEx40)

The patient suffered no complications in the postoperative period.

Written informed consent was obtained from the patient who participated in the study.

### **Discussion**

Pleomorphic adenoma is the most common form of tumor in the parotid gland. Although its characterization is benign, its rate of recurrence is high. Tumors may spread to large areas such as the parapharyngeal space in

Entcase 2016;3:234 Sayfa 6/8



patients with long-term complaints and in those with a late diagnosis. The potential risk of becoming malignant is 1–7 percent as an annual incidence [6]. Masses are usually determined in the neck upon physical examination, and the neck mass in the present study reached a large size. The mass of the patient extended into the parapharyngeal space, and was intraorally detected due to its large size. Large masses result in such complaints as difficulty in breathing and dysphagia in patients due to the resultant narrowing of the air passage in the oropharynx and nasopharynx. Furthermore, in the present study, mobile, smooth surfaced and solid masses were identified in the superficial of sternocleidomastoid muscle, in the ear auricle below the hairy skin, and under the scalp in the frontal region of the patient's head and neck.

Carcinoma ex pleomorphic adenoma is usually seen in women in the sixth and seventh decade of life, and occurs mostly in the parotid gland [7]. The malignant component of carcinoma ex pleomorphic adenoma is demonstrated through the exceeding of the capsule of the benign component, and this is suggestive of invasion and malignancy, raising the risk of metastasis into the regional lymph nodes [8]. Brandwein detected no recurrence or metastasis in tumors that invaded areas smaller than 1.5 mm [9]; although Felix A et al. presented a case in which a carcinoma ex pleomorphic adenoma had been completely encapsulated with regional metastases for 10 months after the onset of the disease [10]. In the present case, metastasis spread to the regional lymph nodes, and regional metastases were also identified in many areas below the skin and in the subcutaneous tissue of the head and neck. A review of literature indicates that such metastasis is uncommon.

A prognosis of carcinoma ex pleomorphic adenoma depends on the degree of invasion and lymph node involvement, and pathological parameters such as local and distant metastases. A prognosis of non-invasive and minimally invasive carcinoma ex pleomorphic adenoma is better than one of invasive carcinoma ex pleomorphic adenoma. The size of the tumor and the level of invasive carcinoma ex pleomorphic adenoma are also important prognostic markers. A clinical prognosis of cancer depends on the carrying out of a complete tumor resection. In addition, a full and aggressive surgical and radiological treatment of carcinoma ex pleomorphic adenoma can increase survival rates in patients .

The treatment of carcinoma ex pleomorphic adenoma varies according to its location, and involves a radical resective procedure. A superficial parotidectomy is applied in the case of non-invasive and minimally invasive carcinoma ex pleomorphic adenoma; and if there has been invasion into the surrounding tissues, a total parotidectomy is carried out. In case of cervical lymph node metastasis, a neck dissection should be performed. Generally, in the event of a perineural invasion, there are indications for radiotherapy in suspected surgical margin resection in the presence of pathologic lymph node in high-grade tumors.

In summary, large tumors that are locally aggressive, and that lead to respiratory failure and cause multiple metastases (frontal region, left ear auricle, left superficial of sternocleidomastoid muscle, below the scalp) just below the surface of the skin in the head and neck region are rare. We believe that our case is very rare and will contribute to literature based on the different clinical picture of the patient.

No sponsorships or competing interests have been disclosed for this article.

#### References

- 1. Speight PM, Barrett AW. Salivary gland tumours. Oral Dis. 2002;8(5):229-40.
- 2. Spiro RH. Salivary neoplasms: overview of a 35-year experience with 2,807 patients. Head Neck Surg. 1986;8(3):177-84.
- 3. Seifert G. Histopathology of malignant salivary gland tumours. Eur J Cancer B Oral Oncol. 1992 ;28B(1):49-56.
- 4. Tortoledo ME, Luna MA, Batsakis JG. Carcinomas ex pleomorphic adenoma and malignant mixed tumors.

Entcase 2016;3:234 Sayfa 7/8



- Histomorphologic indexes. Arch Otolaryngol. 1984;110(3):172-6.
- 5. Chen KT. Metastasizing pleomorphic adenoma of the salivary gland. Cancer. 1978;42(5):2407-11.
- 6. Izzo L, Frati R, Cianfrone F, Sassayannis PG, Costi U, Galati G, Lo Mele L, Kharrub Z, Marini M, Caputo M. Parotid gland cancer: a case report of a primitive adenocarcinoma arising from a multirecurrent pleomorphic adenoma. J Exp Clin Cancer Res. 2004;23(1):153-6.
- 7. Etit D, Tan A, Bayol U, Altinel D, Cumurcu S, Cukurova I. Oncocytic carcinoma ex pleomorphic adenoma. Head Neck Pathol. 2010;4(1):49-52.
- 8. Lung T, Juncar M. Carcinoma ex-pleomorphic adenoma a giant tumor. Chirurgia (Bucur). 2013;108(2):273-6.
- 9. Brandwein M, Huvos AG, Dardick I, Thomas MJ, Theise ND. Noninvasive and minimally invasive carcinoma ex mixed tumor: a clinicopathologic and ploidy study of 12 patients with major salivary tumors of low (or no?) malignant potential. Oral Surg Oral Med Oral Pathol Oral Radiol Endod.1996;81(6):655 64.
- 10. Felix A, Rosa-Santos J, Mendonça ME, Torrinha F, Soares J. Intracapsular carcinoma ex pleomorphic adenoma. Report of a case with unusual metastatic behaviour. Oral Oncol. 2002;38(1):107-10.

### Presented at

Poster olarak Türk Ulusal Kulak Burun Boğaz ve Baş Boyun Cerrahisi 35.kongresi 2-6 Kasım 2013 te sunulmuştur.

Entcase 2016;3:234 Sayfa 8/8