#### ISOLATED COMPLICATED **UNILATERAL** ACUTE **FRONTAL** SINUSITIS OF POLYP ORIGIN OBSTRUCTING THE MOUTH OF THE **FRONTONASAL DUCT**

FRONTONAZAL KANAL AĞZINI TIKAYAN POLİP NEDENLİ İZOLE KOMPLİKE UNİLATERAL AKUT FRONTAL SİNÜZİT Rinoloji

Başvuru: 18.06.2015 Kabul: 27.07.2015 Yayın: 27.07.2015

### Vahit Mutlu<sup>1</sup>, Özgür Yörük<sup>1</sup>, Özalkan Özkan<sup>2</sup>

Frontal sinus drainage is associated with embryological

development. Drainage is usually direct or by way of

rudimentary anterior ethmoid cells into the frontal

recess. The frontal recess is a deep recess in the

anterosuperior part of the middle meatus. A closed

duct, known as the frontonasal duct (FD), forms in the

upper surface of this recess. Narrowing and

obstruction of the FD leads to compromise of frontal

sinus drainage and to sinusitis. Frontal sinus infection

may lead to osteitis in the front wall. If it spreads from

there, it may result in pus accumulation beneath the

frontal periosteum, known as Pott's puffy tumor. We

present a case of polyp causing isolated, unilateral,

complicated, acute frontal sinusitis by obstructing the

FD. To the best of our knowledge, this is first such

<sup>1</sup> Atatürk Üniversitesi Tıp Fakültesi <sup>2</sup> Erzincan Üniversitesi Tıp Fakültesi Mengücek Gazi Eğitim ve Araştırma Hastanesi

report in the literature.

### Özet

#### Abstract

Frontal sinüs drenajı embriyolojik gelişimine bağlıdır. Drenaj genellikle doğrudan veya rudimente ön ethmoidal hücreler voluyla frontal resese olur. Frontal reses orta meanın anterosuperiorunda derin girinti şeklindedir. Bu girintinin üst yüzeyinde kapalı bir kanal şekillenir, bu frontonazal kanal(FK) diye adlandırılır. FK'da daralma ve tıkanma frontal sinüsün drenajında bozulma ve frontal sinüzite neden olur. Frontal sinüs enfeksiyonu, ön duvarda osteite sebep olarak, buradan yayılırsa frontal periosteum altında püy birikimine sebep olabilir ki; buna Pott'un kabarık (puffy) tümörü denir. Bu çalışmada frontonazal kanal ağzını tıkayarak komplike, unilateral, akut frontal sinüzit yapan tek polip olgusunu sunduk. Bildiğimiz kadarıyla bu çalışma, literatürde bu tür ilk rapordur.

Anahtar kelimeler: Frontal Sinüzit, Polip Pott' un Keywords: Frontal sinusitis, Polyp Pott's puffy tumor puffy tümörü

### Introduction

The anterior ethmoid, maxillary and frontal sinuses drain into a region known as the osteomeatal complex in the middle meatus. Narrowing in the osteomeatal complex creates a preparatory environment for sinusitis. Frontal sinus drainage is associated with embryological development. Drainage is usually direct or by way of rudimentary anterior ethmoid cells into the frontal recess. This is a deep recess in the anterosuperior part of the middle meatus. A closed duct, known as the frontonasal duct (FD), forms in the upper surface of this recess. Narrowing and obstruction of the FD leads to compromise of frontal sinus drainage and to sinusitis [1]. Frontal sinus infection may lead to osteitis in the front wall. If the infection spreads from there, it may cause pus accumulation beneath the frontal periosteum, known as Pott's puffy tumor [2]. We describe a very rare case of complicated, unilateral, acute frontal sinusitis of polyp origin obstructing the mouth of the FD in the intranasal region.

#### **Case Report**

Sorumlu Yazar: Vahit Mutlu, Atatürk Üniversitesi Tıp Fakültesi Yakutiye drvahit@gmail.com

Entcase 2015;1:60

Sayfa 1/5

Our patient was a 36-year-old man with headache persisting for the previous 15 days despite the use of drugs and a painful and increasing swelling above the left eyebrow. There was no story previously passed a nasal or sinus surgery and trauma at the case. In the patient, chronic sinusitis and history of allergy was not available. Clinical examination revealed only a small polyp in the left frontal recess (Figure 1) and sensitivity and expansion at palpation in the left frontal sinus anterior wall.

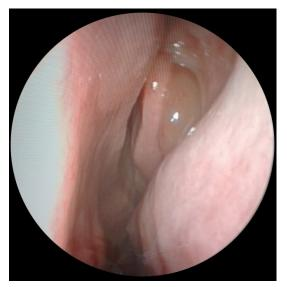

Figure 1 Preoperative endoscopic image

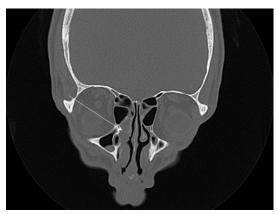

Figure 2 Coronal plane tomography image

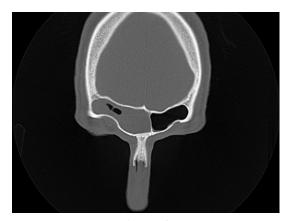

**Figure 3** Coronal plane tomography image

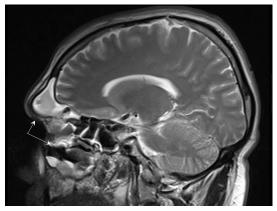

**Figure 4** Sagittal plane magnetic resonance image

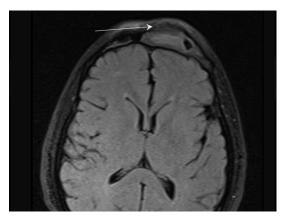

**Figure 5** Axial plane magnetic resonance image

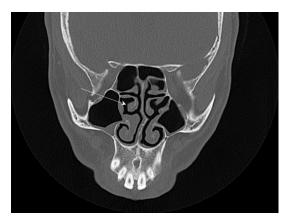

**Figure 6** Coronal plane tomography image

Paranasal sinus tomography and magnetic resonance imaging revealed a polyp obliterating the left FD (Figure 2) and the presence of unilateral sinusitis in the left frontal sinus (Figure 3) and of Pott's puffy tumor at the front of anterior wall of the left frontal sinus (Figure 4-5). No polypoid tissue was observed anywhere other than in the left frontal recess (Figure 6).

Endoscopic sinus surgery was performed, and the intranasal polypoid tissue and pus filling the frontal sinus were completely removed. No problems or recurrence were observed at 3-month follow-up.

### Discussion

The inflammatory polyp is thought to be a membrane hyperplasia caused by chronic inflammation. This pathology is usually allergic in origin, and is most commonly located in the nasal cavity or maxillary sinus. At computed tomography (CT) it is typically observed as a homogeneous soft-tissue mass. When severe, polyps may cause obstruction, leading to the accumulation of secretions and expansion of the sinus walls. At this point, the pathology may resemble tumors, and differentiation at CT becomes difficult [1].Our case involved a polyp obstructing the mouth of the FD at the left frontal recess, resulting in sinusitis and expansion in the left frontal sinus.

Paranasal sinus tomography should be used in treatment-resistant sinuses, in patients who may require surgical intervention and in the presence of complications. Nasal polyposis and acute complicated sinusitis are among the definitive indications for surgery [3].

Paranasal sinus endoscopy can be performed as a diagnostic procedure or as a therapeutic procedure (functional) to clear obstructed sinus ostia. "Functional" endoscopic sinus surgery is usually used for patients in whom medical treatment fails and who have disease of the osteomeatal unit shown by CT or diagnostic endoscopy [4]. The advantages of functional endoscopic surgery include more accurate diagnosis of malformations or obstructing masses causing refractory sinusitis [5], and precise localization and removal of the site of disease with mucosal preservation and restoration of normal mucociliary drainage [6].

Osteomyelitis is a regional complication of sinus inflammation and most commonly occurs in the frontal bone [7]. Infection in the sinus can spread hematogenously, via diploic veins, or by direct extension. Intensive treatment is required. Frontal bone osteomyelitis, known as Pott's puffy tumor, causes lytic destruction of the frontal bone associated with an extracranial soft tissue mass [8]. Pott's puffy tumor, an untreated frontal sinusitis, usually leads to osteomyelitis of the anterior wall of the frontal sinus and subperiosteal abscess formation. The anterior wall of the frontal sinus is thinner than the posterior wall and is more sensitive to abscess formation [9]. Relationship between intracranial complication with Pott's puffy tumor is regarded to be high. The intracranial complications have been observed 67% of patients with Pott's puffy tumor [10]. There wasn't any intracranial complication in our

case.

Pott's puffy tumor is a surgical emergency. Traditionally surgical treatment of Pott's puffy tumor is external approach . It provides direct visualization of pathologic area on the frontal sinus, but this procedure can do cosmetically unfavorable facial scars [11]. Treatment with modern functional endoscopic sinus surgery can usually be performed with minimal invasion [12]. Only a few case reports have described the use of endoscopes in the treatment of Pott's puffy tumor. This is due to the complex anatomy of the frontal recess and to endoscopic surgery still being controversial in this region [11]. In our case, frontal recess polyp, unilateral left frontal sinusitis and Pott's puffy tumor were successfully treated using endoscopic sinus surgery.

In conclusion, patients with single-sided, isolated, complicated sinusitis should receive endoscopic examination. CT should be performed, and emergency endoscopic surgical intervention should be considered. We present a case of polyp causing isolated, unilateral, complicated, acute frontal sinusitis by obstructing the FD, the first such case according to our review of the literature.

### References

- 1. Laine FJ, Smoker WRK. The Ostiomeatal Unit and Endoscopic Surgery: Anatomy, Variations and Imaging Findings in Inflamatory Diseases. AJR 1992; 159: 849-857.
- 2. Remmler D, Roger B: Intracranial complications of frontal sinusitis. Laryngoscop 1980; 90: 1814-24.
- 3. Evans K:Diagnosis and managament of sinusitis BMJ 1994; 309: 1415-1422.
- 4. Kennedy DW. Functional endoscopic sinus surgery. Otolaryngol Head Neck Surg;111: 643-649, 1985.
- 5. Renn WH, Rhoton AL Jr. Microsurgical anatomy of the sellar region. J Neurosurg; 43: 288-298, 1975.
- 6. Schaefer SD, Manning 5, Close LG. Endoscopic paranasal sinus surgery: indications and considerations. Laryngoscope; 99: 1-5, 1989.
- 7. Weber AL. Inflammatory disease of the paranasal sinuses and mucoceles. Otolaryngol Clin North Am; 21 : 421-437, 1988.
- 8. Wells RG, Sty JR, Landers AD. Radiological evaluation of Pott puffy tumor. JAMA; 255: 1331-1334, 1986.
- 9. V. Raja, C. Low, A. Sastry, and B. Moriarty. Pott's puffy tumor following an insect bite. Journal of PostgraduateMedicine, volume: 53, no: 2, pp: 114–116, 2007.
- 10. Ketenci I, Unlu Y, Tuncer B, Vural A. The Pott's puffy tumor: a dangerous sign for intracranial complications. Eur Arch Otorhinolaryngol ;268(12): 1755-63, Dec 2011.
- 11. Jung J, Lee HC, Park H, Lee HM. Endoscopic endonasal treatment of a Pott's puffy tumor. Clinical and Experimental Otorhinolaryngology, volume: 5, no: 2: 112-115, 2012.
- 12. Suwan PT, Mogal S, Chaudhary S. Case Report Pott's puffy tumor: An uncommon clinical entity. Case Reports in Pediatrics, article ID 386104, 4 pages, volume 2012.

### Presented at

11th International Congress of ENT, Ankara, April 2014